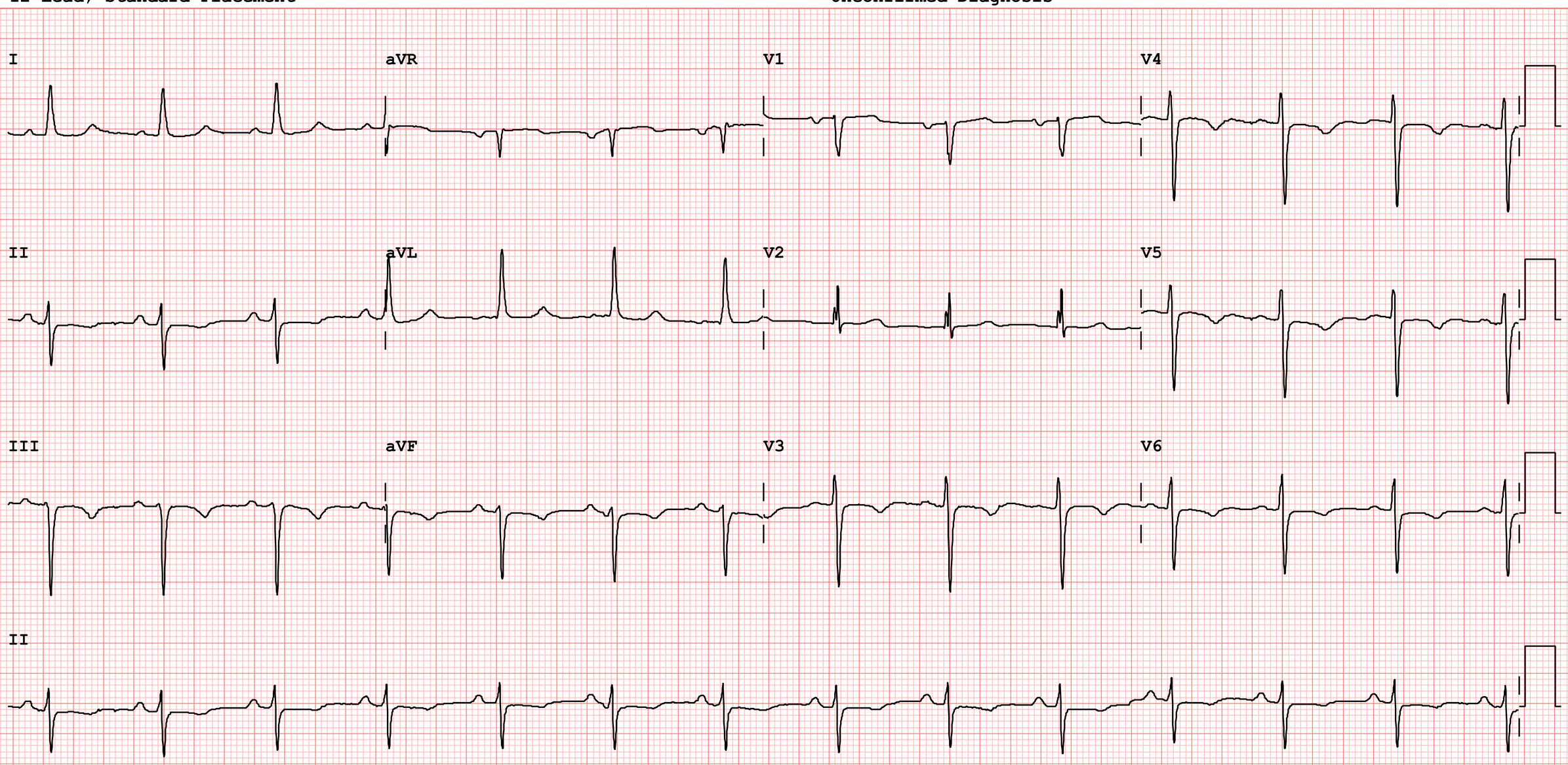
BOTLA PEDDARAO 02/08/2022 12:13:48

60 Years Male SRINIVASA HEART CENTRE,HNK,WGL.

Rate	81	. SINUS RHYTHM	normal P axis, V-rate 50- 99
RR	741	. LEFT ANTERIOR FASCICULAR BLOCK	axis(240,-40), init forces inf
PR	162	. ABNORMAL R-WAVE PROGRESSION, EARLY TRANSITION	QRS area>0 in V2
QRSD	92	. NONSPECIFIC T ABNORMALITIES, DIFFUSE LEADS	T <-0.10mV, ant/lat/inf
QT	405		
QTcB	470		
QTcF	448		
--AXIS--			
P	66		
QRS	-44		
T	-56		

- ABNORMAL ECG -

12 Lead; Standard Placement Unconfirmed Diagnosis



Device: Speed: 25 mm/sec Limb: 10 mm/mV Chest: 10.0 mm/mV F 60~ 0.15-150 Hz 100B CL P?